

Claudin-4, Mitogen-Activated Protein Kinase Kinase 4, and Stratifin Are Markers of Gastric Adenocarcinoma Precursor Lesions

Steven C. Cunningham,^{1,6} Farin Kamangar,⁵ Min P. Kim,⁴ Sommer Hammoud,⁴ Raqeeb Haque,⁴ Christine A. Jacobuzio-Donahue,^{1,2} Anirban Maitra,² Raheela Ashfaq,² Steven Hustinx,⁷ Richard E. Heitmiller,³ Michael A. Choti,³ Keith D. Lillemoe,³ John L. Cameron,³ Charles J. Yeo,^{1,3} Richard D. Schulick,³ and Elizabeth Montgomery²

Departments of ¹Oncology, ²Pathology, and ³Surgery, and ⁴Curriculum in Medicine, The Johns Hopkins University School of Medicine; ⁵Department of Epidemiology, The Johns Hopkins Bloomberg School of Public Health; ⁶Department of Surgery, University of Maryland Medical System, Baltimore, Maryland; and ⁷The Academic Medical Center, Amsterdam, the Netherlands

Abstract

Approximately 23,000 new gastric cancer cases and 12,000 associated deaths occur annually in the United States. Intestinal metaplasia and gastric epithelial dysplasia are precursor lesions to gastric adenocarcinoma, but are not readily detectable clinically, radiographically, or endoscopically. A noninvasive method of precursor detection would require the ability to distinguish precursor lesions from adjacent normal mucosa. In search of such markers, tissue microarrays were prepared for 133 patients of resected gastric adenocarcinoma. Tissue microarrays contained primary cancer, normal stomach, intestinal metaplasia, and gastric epithelial dysplasia and were probed with antibodies against nine potential markers that were either identified in a database of genes overexpressed in gastric adenocarcinoma or were already of interest to our laboratory: claudin-4, mitogen-activated protein kinase kinase 4 (MKK4), 14-3-3 σ (stratifin), S100A4, mesothelin, fascin, topoisomerase II α , HER-2/neu, and epithelial growth factor receptor. Three markers discriminated gastric adenocarcinoma precursor lesions from normal gastric mucosa. Claudin-4 expression

was present in 36 intestinal metaplasia lesions (100%) and 14 gastric epithelial dysplasia lesions (100%), but in only 16 normal stomach samples (15%). MKK4 expression was present in 24 intestinal metaplasia lesions (89%) and 12 gastric epithelial dysplasia lesions (100%), but in only 6 normal stomach samples (8%). Stratifin expression was present in 29 intestinal metaplasia lesions (97%) and 8 gastric epithelial dysplasia lesions (100%), but in only 2 normal stomach samples (3%). Sensitivity and specificity for detection of the precursor lesion intestinal metaplasia were 100% and 85%, respectively, for claudin-4; 89% and 92%, respectively, for MKK4; and 97% and 97%, respectively, for stratifin. In primary cancers, 123 of 125 (98.4%) were positive for claudin-4, 116 of 126 (94%) for MKK4, and 111 of 120 (92%) for stratifin. In conclusion, claudin-4, MKK4, and stratifin immunolabeling detects precursor lesions of gastric adenocarcinoma that are otherwise clinically, radiographically, and endoscopically inapparent. These findings may prove useful in the diagnosis and therapeutic targeting of gastric adenocarcinoma precursor lesions. (Cancer Epidemiol Biomarkers Prev 2006;15(2):281–7)

Introduction

There are an estimated 22,710 new cases per year of gastric cancer in the United States, and ~11,780 of those patients will die of their disease (1). Gastric adenocarcinoma remains the second leading cause of cancer death worldwide, accounting for ~10% of all newly diagnosed cancers. Intestinal metaplasia is an asymptomatic, radiologically and endoscopically undetectable lesion considered to be premalignant. In 1955, Morson (2-4) first described the possible transition from intestinal metaplasia to gastric epithelial dysplasia to the development of gastric adenocarcinoma, and Correa (5) later developed the model of histologic progression in gastric adenocarcinoma. Since then, distinctive patterns of gene expression in gastric adenocarcinoma, intestinal metaplasia, and normal stomach have been identified using DNA microarray technology and a

large number of genes have been shown to be up-regulated in gastric adenocarcinoma compared with normal stomach (12- to 49-fold; refs. 6, 7).

Using these publicly available data, we sought to investigate whether any of the genes up-regulated in gastric adenocarcinoma might also be expressed in precursor lesions. We identified three targets, claudin-4, mitogen-activated protein kinase kinase 4 (MKK4), and 14-3-3 σ (stratifin), that were selectively expressed in intestinal metaplasia and gastric epithelial dysplasia but not in normal stomach.

One of these, claudin-4, is a member of the claudin gene family that has been identified in several independent gene expression profiles to be up-regulated in a variety of tumors (8-13) and, importantly, in premalignant lesions of the pancreas (14) and esophagus (15). The homology of claudin-4 to *Clostridium perfringens* enterotoxin (CPE) receptor suggests that this protein may be a potential target for therapeutic intervention and, indeed, preliminary studies in cell lines and xenografts have shown some promise in this regard (16, 17).

No report, to our knowledge, has evaluated the expression of claudin-4, MKK4, or stratifin in gastric adenocarcinoma, its precursor lesions, and corresponding normal mucosa. In this study, we report the expression pattern of these proteins in normal gastric mucosa, premalignant intestinal metaplasia and gastric epithelial dysplasia, invasive gastric adenocarcinoma, and gastric adenocarcinoma metastases.

Received 7/22/05; revised 10/15/05; accepted 12/19/05.

The costs of publication of this article were defrayed in part by the payment of page charges. This article must therefore be hereby marked advertisement in accordance with 18 U.S.C. Section 1734 solely to indicate this fact.

Note: R.D. Schulick and E. Montgomery contributed equally to this work and should be regarded as joint senior authors. R.E. Heitmiller is currently in Department of Surgery, Union Memorial Hospital, Baltimore, MD 21218. K.D. Lillemoe is currently in Department of Surgery, Indiana University, Indianapolis, IN 46202. M.P. Kim is currently in Department of Surgery, Beth Israel Deaconess Medical Center, Boston, MA 02215.

Requests for reprints: Elizabeth Montgomery, Department of Pathology, Johns Hopkins Hospital, Weinberg 2442, 401 North Broadway, Baltimore MD 21231. Phone: 410-614-2308; Fax: 443-287-3818. E-mail: emontgom@jhmi.edu

Copyright © 2006 American Association for Cancer Research.

doi:10.1158/1055-9965.EPI-05-0539

Materials and Methods

Tissue Microarrays. After approval from Johns Hopkins University Institutional Review Board, paraffin-embedded material from patients undergoing surgical resection at the Johns Hopkins Hospital was used for this study. Seven tissue microarrays, representing 133 patients, were constructed containing primary, metastatic cancer, and nonneoplastic stomach. Tissue microarrays were constructed using a manual Tissue Puncher/Arrayer (Beecher Instruments, Silver Spring, MD) as previously described (18). To avoid geographic or spatial patterning artifacts, the samples were not grouped by histology but were arranged in a semirandom pattern. For each selected lesion, a 1.4-mm core was punched from the donor block and a total of 99 cores was arrayed per block. Several serial sections were cut from all tissue microarrays, one of which was stained with H&E as a reference. Because serial sectioning of the tissue microarrays results in less than perfect application of every one of the 99 samples (1.4 mm), most arrays actually have fewer than 99 samples. Consequently, the number of samples available for immunolabeling may differ from antibody to antibody.

Immunohistochemistry. Claudin-4, MKK4, and stratifin expression was assessed by immunohistochemistry in 125, 124, and 120 gastric adenocarcinoma patient specimens, respectively. Immunohistochemistry was done on 5 µm paraffin sections of gastric tissue microarrays. Immunohistochemical analysis was done using the TECHMATE 1000 system (Ventana, Tucson, AZ). Monoclonal mouse antibodies recognizing claudin-4 (Zymed Laboratory, Inc., South San Francisco, CA), MKK4 (Novocastra, Newcastle upon Tyne, United Kingdom), or stratifin (NeoVision, Fremont, CA) were used at dilutions of 1:500, 1:40, and 1:100, respectively. Secondary antibody application and color development were done using the CHEM MATE 3AB-AB2Biotin (Biotinylated Link) and Detection Kit Peroxidase/DAB (Ventana Medical Systems, Cambridgeshire, United Kingdom) according to the instructions of the manufacturer (11). Each immunohistochemical sample was evaluated by

two or three individuals (E. Montgomery, S.C. Cunningham, and C.A. Iacobuzio-Donahue), with agreement in all cases, using the following criteria: For claudin-4, 0 = absence of membrane staining; +1 = some membrane staining evident; 2+ = strong membrane staining; 3+ = very strong, complete membrane staining (Fig. 1); for MKK4, 0 = absence of cytoplasmic staining, 1+ = moderate cytoplasmic staining; 2+ = strong cytoplasmic staining (Fig. 2); and for stratifin, 0 = absence of staining; 1 = moderate cytoplasmic or perinuclear staining; and 2 = strong cytoplasmic or perinuclear staining (Fig. 3).

Expression of S100A4 (DAKO, Carpinteria, CA; dilution 1:500), mesothelin (clone 5B2, Novocastra; dilution 1:20), fascin (clone 55K-2, DAKO; dilution 1:100), topoisomerase II (Novocastra; dilution 1:100), HER-2/neu (DAKO; prediluted), and epithelial growth factor receptor (Ventana Medical Systems; dilution 1:50) were evaluated in the same tissue microarrays.

The possibility of nonspecific antibody interactions is different for each of these three antibodies. We have confirmed specificity of the anti-MKK4 antibody by calibrating the immunohistochemistry assay to known actual genetic status of the samples (19). Claudin-4 antibody specificity is shown by the internal controls on the tissue microarrays that contain the well-described intensely labeled positive-control colonic epithelium and the nonlabeled negative-control gastric epithelium (20). Stratifin, a substantially less well-characterized molecule, showed the immunohistochemical pattern previously reported (21).

Data Analysis. The proportion of positive samples was calculated in primary cancer, metastatic cancer, intestinal metaplasia, and normal gastric samples. The sensitivity of the test was calculated as the proportion of positive results (a score of 1+ or higher) in intestinal metaplasia samples. Specificity was calculated as the proportion of negative results in normal gastric tissue samples. Binomial exact 95% confidence intervals (95% CI) were calculated for sensitivities and specificities using Stata version 8.0 (Stata Corporation, College Station, TX).

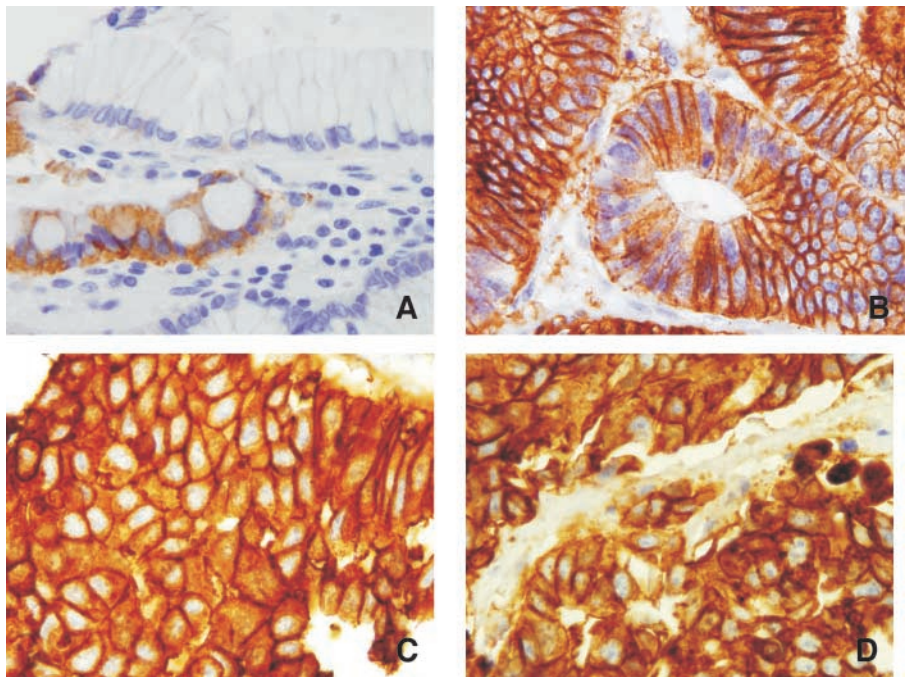

Figure 1. Claudin-4 immunolabeling. **A.** Normal gastric mucosa, nonlabeling, with apposing 2+ labeled intestinal metaplasia. **B to D.** Gastric epithelial dysplasia, primary cancer, and metastatic cancer, respectively, showing 3+ immunolabeling. Magnification, ×100.

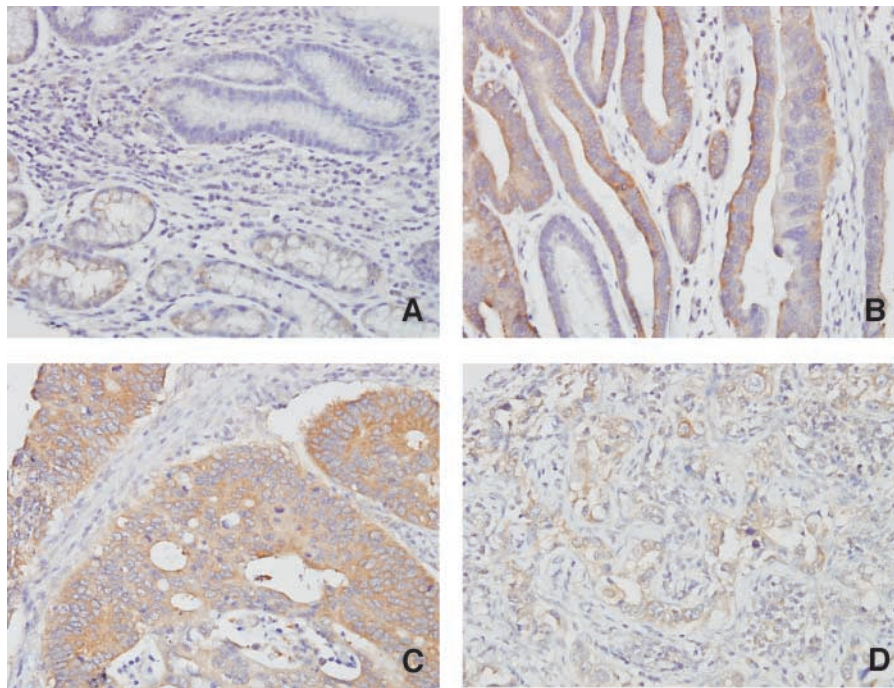

Figure 2. MKK4 immunolabeling. **A.** Normal gastric mucosa, nonlabeling, with apposing 1+ labeled intestinal metaplasia. **B to D.** Gastric epithelial dysplasia, primary cancer, and metastatic cancer, respectively, showing 2+ immunolabeling in (*B* and *C*), and 1+ in (*D*). Magnification, $\times 40$.

Results

Patients. Of the 436 gastric adenocarcinoma patients operated on at the Johns Hopkins Hospital from 1984 to 2002, 133 operated before December 1994 were selected for this study. Detailed characteristics of these 436 patients have been reported (22, 23). Briefly, the patients in the current study were predominately male (66%) with a median age at operation of

65 years. Pain, weight loss, and dysphagia were the most common presenting symptoms. Eighty-five (20%) cancers were stage I; 83 (19%) stage II; 145 (34%) stage III; and 117 (27%) stage IV. The primary tumors were distributed throughout the anatomic areas of the stomach: 26% in the antrum, 23% in the cardia, 7% along the lesser curvature, 5% in the body, 4% in the fundus, 4% in the pylorus, 2% along the greater curvature, and 30% elsewhere or overlapping in the stomach. The

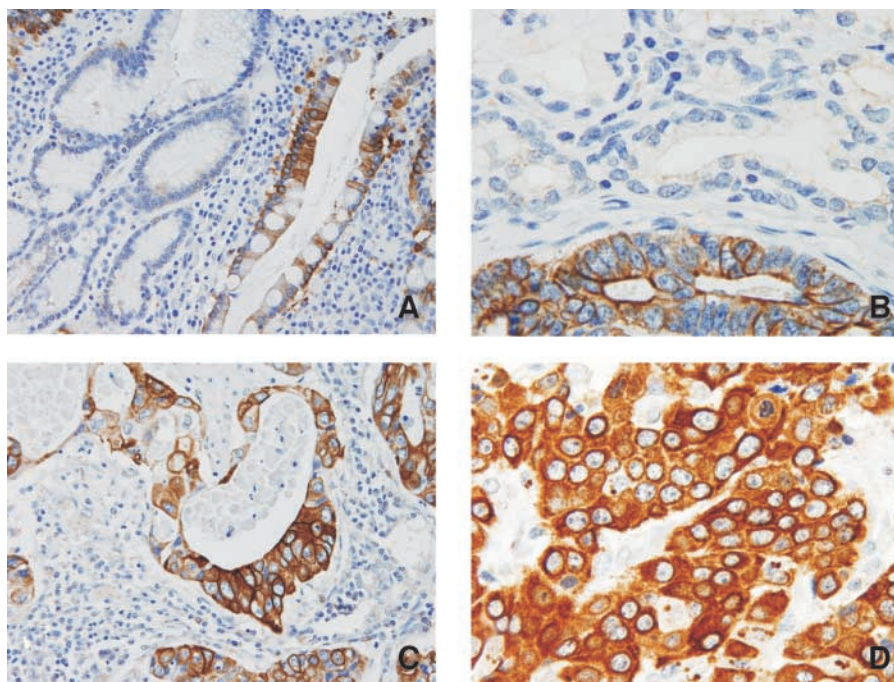

Figure 3. Stratifin immunolabeling. **A.** Normal gastric mucosa, nonlabeling, with apposing 2+ labeled intestinal metaplasia. **B to D.** Gastric epithelial dysplasia, primary cancer, and metastatic cancer, respectively, showing 2+ immunolabeling. Magnification, $\times 100$.

Table 1. Claudin-4 immunolabeling of primary and metastatic gastric adenocarcinoma, normal stomach, and gastric intestinal metaplasia

Score*	Normal stomach (n = 109)	Intestinal metaplasia (n = 36)	Dysplasia (n = 14)	Primary cancer (n = 125)	Metastatic cancer (n = 71)
0	93 (85%)	0	0	2 (2%)	0
All +	16 (15%)	36 (100%)	14 (100%)	123 (98%)	71 (100%)
1+	5 (5%)	0	0	8 (6%)	4 (6%)
2+	10 (9%)	20 (56%)	3 (21%)	44 (35%)	28 (39%)
3+	1 (1%)	16 (44%)	11 (79%)	71 (57%)	39 (55%)

*See text for description of scoring system.

majority (72%) of these patients had tumors of diffuse Lauren histologic type.

Immunohistochemistry. Tissue microarrays were labeled with antibodies recognizing S100A4, mesothelin, fascin, topoisomerase II α , HER-2/neu, and epithelial growth factor receptor, but none of these antibodies was able to detect a statistically significant difference in immunolabeling between precursor lesions and normal gastric mucosa (data not shown).

Claudin-4. Claudin-4 immunolabeling results are shown in Table 1 and Fig. 1. Normal gastric mucosa distant from the primary cancer was available from 109 gastric adenocarcinoma patients on the tissue microarrays. Only 16 (15%) of these patients' normal mucosa showed claudin-4 immunolabeling. Nearly all of those normal stomach samples with positive claudin-4 labeling had only very weak (1+) or moderate (2+) intensity, whereas only 1 (1%) case had very intense (3+) labeling.

There were 36 intestinal metaplasia and 14 gastric epithelial dysplasia lesions available for immunolabeling on the tissue microarrays. In contrast to the normal mucosa, 100% of the intestinal metaplasia lesions and 100% of the gastric epithelial dysplasia lesions showed positive claudin-4 immunolabeling. Claudin-4 labeling occurred in a predominantly membranous pattern, although minor amounts of cytoplasmic labeling were also noted. The labeling was generally intense (2+ or 3+), with no case receiving a score of 1+. This intensity of the intestinal metaplasia labeling was divided nearly evenly between 2+ ($n = 20$, 56%) and 3+ ($n = 16$, 44%). The labeling intensity of the more advanced gastric epithelial dysplasia lesions in contrast was predominantly 3+ ($n = 11$, 79%), compared with 2+ ($n = 3$, 21%). The sensitivity and specificity of claudin-4 to distinguish intestinal metaplasia from normal stomach were 100% (95% CI, 90-100%) and 85% (95% CI, 77-91%), respectively.

Of 125 primary cancers evaluated by claudin-4 immunolabeling, 2 (2%) were scored 0, whereas 123 (98%) were scored 1+ (6%), 2+ (35%), and 3+ (57%). All 71 metastatic lesions of the tissue microarrays showed positive claudin-4 labeling, 67 (94%) of which showed intense (2+ or 3+) labeling. Similar to the intestinal metaplasia and gastric epithelial dysplasia immunolabeling results, claudin-4 labeling of the primary gastric adenocarcinoma and metastatic lesions occurred in a predominantly membranous pattern, although minor amounts of cytoplasmic labeling were also noted.

MKK4. MKK4 immunolabeling results are shown in Table 2 and Fig. 2. Normal gastric mucosa distant from the primary cancer was available from 76 gastric adenocarcinoma patients on the tissue microarrays. Of these, only 6 (8%) showed MKK4 immunolabeling. All of those normal stomach samples with positive MKK4 labeling showed only moderate (1+) labeling.

There were 27 intestinal metaplasia and 12 gastric epithelial dysplasia lesions available for MKK4 immunolabeling on the tissue microarrays. In contrast to the normal mucosa, 89% of the intestinal metaplasia lesions and 100% of the gastric epithelial dysplasia lesions showed positive MKK4 immunolabeling. MKK4 labeling occurred in a cytoplasmic pattern. The labeling was generally moderate (1+), with a few more strongly labeling cases (2+). The labeling of the more advanced, gastric epithelial dysplasia, lesions in contrast was correspondingly more intense, with half the positive cases scoring strongly (2+) and half scoring moderately (1+), compared with the earlier, intestinal metaplasia, lesions, only 4% of which scored strongly (2+). The sensitivity and specificity of MKK4 to distinguish intestinal metaplasia from normal stomach were 89% (95% CI, 71-98%) and 92% (95% CI, 84-97%), respectively.

Of 124 primary cancers evaluated by MKK4 immunolabeling, 9 (7%) were scored 0, whereas 115 (93%) were scored 1+ (64%) and 2+ (28%). Seventy of the 73 metastatic lesions (96%) of the tissue microarrays showed positive MKK4 labeling. As with intestinal metaplasia and gastric epithelial dysplasia immunolabeling results, MKK4 labeling of the primary gastric adenocarcinoma and metastatic lesions occurred in a cytoplasmic pattern.

Stratifyn. Stratifyn immunolabeling results are shown in Table 3 and Fig. 3. Normal gastric mucosa distant from the primary cancer was available from 64 gastric adenocarcinoma patients on the tissue microarrays. Of these, only 2 (3%) showed stratifyn immunolabeling. No cases of normal stomach with strong positive stratifyn labeling (2+) were observed.

There were 30 intestinal metaplasia and 8 gastric epithelial dysplasia lesions available for stratifyn immunolabeling on the tissue microarrays. In contrast to the normal mucosa, 97% of the intestinal metaplasia lesions and 100% of the gastric epithelial dysplasia lesions showed positive stratifyn immunolabeling. Stratifyn labeling occurred in a predominantly perinuclear and cytoplasmic pattern, but occasionally was membranous. The labeling of the intestinal metaplasia and

Table 2. MKK4 immunolabeling of primary and metastatic gastric adenocarcinoma, normal stomach, and gastric intestinal metaplasia

Score*	Normal stomach (n = 76)	Intestinal metaplasia (n = 27)	Dysplasia (n = 12)	Primary cancer (n = 124)	Metastatic cancer (n = 73)
0	70 (92%)	3 (11%)	0	9 (7%)	3 (4%)
All +	6 (8%)	24 (89%)	12 (100%)	115 (93%)	70 (96%)
1+	6 (8%)	23 (85%)	6 (50%)	80 (64%)	58 (80%)
2+	0	1 (4%)	6 (50%)	35 (28%)	12 (16%)

*See text for description of scoring system.

Table 3. Stratifin immunolabeling of primary and metastatic gastric adenocarcinoma, normal stomach, and gastric intestinal metaplasia

Score*	Normal stomach (n = 64)	Intestinal metaplasia (n = 30)	Dysplasia (n = 8)	Primary cancer (n = 120)	Metastatic cancer (n = 71)
0	62 (97%)	1 (3%)	0	9 (8%)	2 (3%)
All +	2 (3%)	29 (97%)	8 (100%)	111 (93%)	69 (97%)
1+	2 (3%)	24 (80%)	5 (62%)	76 (63%)	49 (69%)
2+	0	5 (17%)	3 (38%)	35 (29%)	20 (28%)

*See text for description of scoring system.

gastric epithelial dysplasia lesions was generally moderate (1+), with a few more strongly labeled cases (2+). The sensitivity and specificity of stratifin to distinguish intestinal metaplasia from normal stomach were 97% (95% CI, 0.83-0.99) and 97% (95% CI, 0.89-0.99), respectively.

Of 120 primary cancers evaluated by stratifin immunolabeling, 9 (8%) were scored 0, whereas 111 (93%) were scored 1+ (63%) and 2+ (29%). Of 71 metastatic lesions, 69 (97%) of the tissue microarrays showed positive stratifin labeling. As with intestinal metaplasia and gastric epithelial dysplasia immunolabeling results, stratifin labeling of the primary gastric adenocarcinoma and metastatic lesions occurred in a predominantly perinuclear and cytoplasmic pattern.

Discussion

Gastric adenocarcinoma, like most other solid tumors, is thought to develop in a stepwise fashion. This pattern of carcinogenesis has been well described in the colon (24) and the pancreas (25), and will likely be described in greater detail in the stomach as well. As early as 1955, such a progression model was anticipated by Morson (2-4) who first described the transition from normal mucosa to intestinal metaplasia to gastric epithelial dysplasia to the development of gastric adenocarcinoma. More recently, distinctive patterns of gene expression in premalignant gastric mucosa and gastric cancer have been published (6), providing a framework for a gastric adenocarcinoma progression model. Our immunolabeling results are consistent with a progression model of gastric carcinogenesis insofar as the quantity (number of positive cases) and quality (intensity of labeling) generally increase from normal gastric mucosa to intestinal metaplasia to gastric epithelial dysplasia, primary cancers, and metastatic lesions. The exact molecular steps in the progression model analogous to colon and pancreas remain to be elucidated.

Intestinal metaplasia is not a single pathologic entity, but a spectrum of lesions ranging from near-normal mucosa to near-dysplastic mucosa. Classification schemes for intestinal metaplasia subtypes have been developed, typically dividing lesions into the categories complete and incomplete, based on the mucin content of the columnar-type and goblet cells (26, 27). Conflicting data exist regarding the prognostic significance of the subtypes. Studies from the 1980s and early 1990s suggested that the incomplete type carries a greater potential for malignancy (28-30) but recent studies have been more consistent with the notion intestinal metaplasia subtype is a poor predictor of future cancer risk (31). Intestinal metaplasia can occur anywhere in the stomach and, although there are differences between the gastric cardia and the stomach distal to the cardia, such as the increasing incidence of cardia lesions compared with distal tumors, intestinal metaplasia is considered to be premalignant in both the cardia (32) and the stomach distal to the cardia (33).

Claudins, together with occludin and junctional adhesion molecules, are the major components of intercellular tight junctions. These proteins function predominately in paracellular transport and are expressed on both epithelial and

endothelial cells. Overexpression of claudin proteins has previously been reported in invasive cancers derived from epithelial tissues. Although *claudin-4* has been shown by gene expression profiling to be overexpressed in pancreas (9, 34), breast (10), ovarian (11, 12), and gastric cancers (7, 13), overexpression of claudin-4 has not, to our knowledge, been previously reported in intestinal metaplasia lesions associated with gastric adenocarcinoma.

Claudin-4 is a functional receptor for CPE receptor, and this characteristic has already been successfully exploited in cell lines and xenografts (16, 17). Another therapeutic possibility is that the fragment of CPE bound by claudin-4 could be attached to a cytotoxic substance for administration to patients with claudin-4-overexpressing tumors. However, the expression of claudin-4 on a variety of other, normal human tissues, including lung, liver, small and large bowel, and kidney, suggests that local delivery may be advantageous over systemic administration, where the dose-limiting toxicities may be prohibitive. The high sensitivity and specificity of anti-claudin-4 immunolabeling presented here, the observation that intestinal metaplasia reliably and robustly expresses claudin-4 in the cell membrane of gastric adenocarcinoma, intestinal metaplasia, and gastric epithelial dysplasia, and the *claudin-4* homology to the CPE receptor suggests that local, topical approaches may indeed be feasible.

The biological significance of alterations in the expression of tight junction proteins in cancer is poorly understood. E-cadherin functions in intercellular adhesion and mutation of the gene is the most common genetic alteration known in diffuse-type gastric cancers, which display highly abnormal adhesion characteristics. Claudin is up-regulated in a variety of tumor types, but the causes and consequences of increased claudin expression in gastric cancer and its precursor lesions are poorly understood. Studies of mutations in the claudin genes, as well as investigation into their altered structure, subcellular localization, and function in gastric tumor may bring new insight into the role of claudin-4 in gastric adenocarcinoma pathogenesis.

MKK4 (also known as *JNKK1*, *MAP2K4*, and *SEK1*), located on chromosome 17p11 proximal to the *p53* tumor-suppressor gene, is thought to be a tumor-suppressor gene itself because it is mutated in ~4% of tumors of many types, e.g., pancreas, biliary, breast, and colon (35-37). *MKK4* is a central mediator of the c-Jun-NH₂-kinase cascade, whose members bear high homology with the related extracellular signal-regulated kinase and p38 cascades in the mitogen-activated protein kinase family. Activation of Ras can trigger a series of events whereby the extracellular signal-regulated kinase cascade sends a proliferative signal, but it can also activate the c-Jun-NH₂-kinase pathway to cause apoptosis (38). Data regarding the role of *MKK4* in carcinogenesis are conflicting. Despite the widely understood role of *MKK4* as a tumor suppressor (35-37), Wang et al. (39) recently published evidence of *MKK4* prooncogenic activity. Previous studies in our laboratory, using the same tissue microarrays as in the present study, revealed that a lack of tumor *MKK4* expression correlated with decreased patient survival (22, 23) and, therefore, support a tumor-suppressive role.

At first glance, it may seem counterintuitive that expression of a tumor suppressor like *MKK4* is found to be a good marker of precursor lesions. One might expect that, instead, an oncogene would be more likely to serve this purpose. Nevertheless, it may be that in its role as a central mediator of the cell stress response, *MKK4* is expressed in the progression toward intestinal metaplasia. Indeed, we have observed that sections of normal stomach that show histologic evidence of injury and repair show positive *MKK4* immunolabeling, whereas quiescent samples of normal stomach do not. Consistent with the multistep model of GAC proposed by Morson (2-4) and by Correa (5), we might indeed expect that intestinal metaplasia has resulted from a progression through an initial insult like chronic gastritis and may persistently express stress-response proteins like *MKK4*, even in the absence of ongoing repair. Accordingly, we have eliminated cases of both normal stomach and intestinal metaplasia that have histologic evidence of ongoing repair and the ability of *MKK4* to distinguish intestinal metaplasia from normal stomach persists.

Stratifin is a member of the 14-3-3 family of highly conserved dimer proteins that have thus far been shown to interact with over 100 other cellular proteins, predominantly those with a phosphoserine- or phosphothreonine-containing motif, suggesting a role as a general biochemical regulator (reviewed in refs. 40-42). Indeed, 14-3-3 proteins participate in such diverse cellular processes as cell cycle progression, apoptosis, signal transduction, stress response, cytoskeleton organization, and viral and bacterial pathogenesis. Given the staggeringly wide array of cellular functions involving such ubiquitous proteins, speculation regarding the specific role of stratifin in gastric carcinogenesis is premature. In fact, there are conflicting reports on level of activation of stratifin in cancers of various organs. For example, stratifin expression is reported to be up-regulated in some pancreas (43, 44), lung (45), and head-and-neck (46) carcinomas, but down-regulated in other breast (47), prostate (48), liver (49), and squamous cell carcinomas (50, 51). Interestingly, but consistent with the promiscuity of stratifin, we observed stratifin immunolabeling in a variety of patterns, including perinuclear, cytoplasmic, and, in gastric epithelial dysplasia, membranous.

Other markers of gastric intestinal metaplasia have been reported, including the Das-1 monoclonal antibody (52) and liver-intestinal cadherin (53). Grotzinger et al. studied 30 patients of whom only 12 had intestinal metaplasia, and in all cases of intestinal metaplasia, liver-intestinal cadherin staining was positive. The small sample size, however, makes meaningful interpretation difficult. Mirza et al. studied the ability of the Barrett's epithelium marker Das-1 to detect gastric intestinal metaplasia and found positive immunolabeling of intestinal metaplasia in 35% of noncancer patient samples and in 93% of cancer patient samples. Claudin-4 has the advantage of higher sensitivity (100%), and combined with *MKK4* and stratifin, the specificity also approached 100%. Furthermore, claudin-4 has a clear therapeutic approach through the well-characterized homology to the CPE receptor.

In conclusion, we present a panel of three markers identifying the gastric adenocarcinoma precursor lesions intestinal metaplasia and gastric epithelial dysplasia. The combination of claudin-4, *MKK4*, and stratifin immunolabeling may provide nearly 100% sensitivity and specificity in identifying gastric adenocarcinoma precursor lesions. Currently, only claudin-4, on the basis of the CPE receptor homology, has an immediate possibility for diagnostic and therapeutic application in patients. However, because all three have a reasonable sensitivity and specificity, it may be possible to design labeled antibodies that could be applied endoscopically, without invasive biopsy, and then detected during the same endoscopy as they identify gastric adenocarcinoma precursor lesions. Furthermore, compared with chromoendoscopic

methods using vital dyes that have been associated with DNA damage (54), a labeled antibody solution may be comparatively less genotoxic. For example, for patients with increased risk of gastric cancer, such as those with dietary, racial, or familial risks of gastric adenocarcinoma or those who have had a resection of gastric adenocarcinoma, the ability to detect asymptomatic precursor lesions may have therapeutic benefit. Further clinical studies are warranted to evaluate these markers, both in cancer patients at risk for gastric adenocarcinoma recurrence after resection, and in high-risk patients who do not yet have a diagnosis of cancer.

References

1. Jemal A, Tiwari RC, Murray T, et al. Cancer statistics, 2004. *CA Cancer J Clin* 2004;54:8-29.
2. Morson BC. Gastric polyps composed of intestinal epithelium. *Br J Cancer* 1955;9:550-7.
3. Morson BC. Carcinoma arising from areas of intestinal metaplasia in the gastric mucosa. *Br J Cancer* 1955;9:377-85.
4. Morson BC. Intestinal metaplasia of the gastric mucosa. *Br J Cancer* 1955;9:365-76.
5. Correa P. Human gastric carcinogenesis: a multistep and multifactorial process—First American Cancer Society Award Lecture on Cancer Epidemiology and Prevention. *Cancer Res* 1992;52:6735-40.
6. Boussioutas A, Li H, Liu J, et al. Distinctive patterns of gene expression in premalignant gastric mucosa and gastric cancer. *Cancer Res* 2003;63:2569-77.
7. SAGEmap. Serial analysis of gene expression. National Center for Biotechnology Information, 2004. Accessed 2004 March 2.
8. Iacobuzio-Donahue CA, Maitra A, Shen-Ong GL, et al. Discovery of novel tumor markers of pancreatic cancer using global gene expression technology. *Am J Pathol* 2002;160:1239-49.
9. Ryu B, Jones J, Blades NJ, et al. Relationships and differentially expressed genes among pancreatic cancers examined by large-scale serial analysis of gene expression. *Cancer Res* 2002;62:819-26.
10. Nacht M, Ferguson AT, Zhang W, et al. Combining serial analysis of gene expression and array technologies to identify genes differentially expressed in breast cancer. *Cancer Res* 1999;59:5464-70.
11. Hough CD, Sherman-Baust CA, Pizer ES, et al. Large-scale serial analysis of gene expression reveals genes differentially expressed in ovarian cancer. *Cancer Res* 2000;60:6281-7.
12. Rangel LB, Agarwal R, D'Souza T, et al. Tight junction proteins claudin-3 and claudin-4 are frequently overexpressed in ovarian cancer but not in ovarian cystadenomas. *Clin Cancer Res* 2003;9:2567-75.
13. Ji J, Chen X, Leung SY, et al. Comprehensive analysis of the gene expression profiles in human gastric cancer cell lines. *Oncogene* 2002;21:6549-56.
14. Nichols LS, Ashfaq R, Iacobuzio-Donahue CA. Claudin 4 protein expression in primary and metastatic pancreatic cancer: support for use as a therapeutic target. *Am J Clin Pathol* 2004;121:226-30.
15. Montgomery E, Mamelak AJ, Gibson M, et al. Overexpression of claudin proteins in esophageal adenocarcinoma and its precursor lesions. *Appl Immunohistochem Mol Morphol*. In press 2006.
16. Michl P, Buchholz M, Rolke M, et al. Claudin-4: a new target for pancreatic cancer treatment using *Clostridium perfringens* enterotoxin. *Gastroenterology* 2001;121:678-84.
17. Kominsky SL, Vali M, Korz D, et al. *Clostridium perfringens* enterotoxin elicits rapid and specific cytolysis of breast carcinoma cells mediated through tight junction proteins claudin 3 and 4. *Am J Pathol* 2004;164:1627-33.
18. Manley S, Mucci NR, De Marzo AM, Rubin MA. Relational database structure to manage high-density tissue microarray data and images for pathology studies focusing on clinical outcome: the prostate specialized program of research excellence model. *Am J Pathol* 2001;159:837-43.
19. Xin W, Yun KJ, Ricci F, et al. MAP2K4/MKK4 expression in pancreatic cancer: genetic validation of immunohistochemistry and relationship to disease course. *Clin Cancer Res* 2004;10:8516-20.
20. Rahner C, Mitic LL, Anderson JM. Heterogeneity in expression and subcellular localization of claudins 2, 3, 4, and 5 in the rat liver, pancreas, and gut. *Gastroenterology* 2001;120:411-22.
21. Mhawech P, Grelot V, Assaly M, Herrmann F. Immunohistochemical expression of 14-3-3 protein in human urological and gynecological tumors using a multi-tumor microarray analysis. *Pathol Int* 2005;55:77-82.
22. Cunningham SC, Kamangar F, Kim MP, et al. Survival after gastric adenocarcinoma resection: eighteen-year experience at a single institution. *J Gastrointest Surg* 2005;9:718-25.
23. Cunningham SC, Kamangar F, Kim MP, et al. Mkk4 status predicts survival after resection of gastric adenocarcinoma. *Arch Surg*. In press 2006.
24. Vogelstein B, Fearon ER, Hamilton SR, et al. Genetic alterations during colorectal-tumor development. *N Engl J Med* 1988;319:525-32.
25. Maitra A, Adsay NV, Argani P, et al. Multicomponent analysis of the pancreatic adenocarcinoma progression model using a pancreatic intra-epithelial neoplasia tissue microarray. *Mod Pathol* 2003;16:902-12.
26. Jass JR. Role of intestinal metaplasia in the histogenesis of gastric carcinoma. *J Clin Pathol* 1980;33:801-10.

27. Filipe MI, Potet F, Bogomoletz WV, et al. Incomplete sulphomucin-secreting intestinal metaplasia for gastric cancer. Preliminary data from a prospective study from three centres. *Gut* 1985;26:1319–26.
28. Filipe MI, Munoz N, Matko I, et al. Intestinal metaplasia types and the risk of gastric cancer: a cohort study in Slovenia. *Int J Cancer* 1994;57:324–9.
29. Huang CB, Xu J, Huang JF, Meng XY. Sulphomucin colonic type intestinal metaplasia and carcinoma in the stomach. A histochemical study of 115 cases obtained by biopsy. *Cancer* 1986;57:1370–5.
30. Rokkas T, Filipe MI, Sladen GE. Detection of an increased incidence of early gastric cancer in patients with intestinal metaplasia type III who are closely followed up. *Gut* 1991;32:1110–3.
31. El-Zimaity HM, Ramchatesingh J, Saeed MA, Graham DY. Gastric intestinal metaplasia: subtypes and natural history. *J Clin Pathol* 2001;54:679–83.
32. Ruol A, Parenti A, Zaninotto G, et al. Intestinal metaplasia is the probable common precursor of adenocarcinoma in Barrett esophagus and adenocarcinoma of the gastric cardia. *Cancer* 2000;88:2520–8.
33. Stemmermann GN, Fenoglio-Preiser C. Gastric carcinoma distal to the cardia: a review of the epidemiological pathology of the precursors to a preventable cancer. *Pathology* 2002;34:494–503.
34. Iacobuzio-Donahue CA, Maitra A, Olsen M, et al. Exploration of global gene expression patterns in pancreatic adenocarcinoma using cDNA microarrays. *Am J Pathol* 2003;162:1151–62.
35. Teng DH, Perry WL III, Hogan JK, et al. Human mitogen-activated protein kinase 4 as a candidate tumor suppressor. *Cancer Res* 1997;57:4177–82.
36. Su GH, Hilgers W, Shekher MC, et al. Alterations in pancreatic, biliary, and breast carcinomas support MKK4 as a genetically targeted tumor suppressor gene. *Cancer Res* 1998;58:2339–42.
37. Parsons DW, Wang TL, Samuels Y, et al. Colorectal cancer: mutations in a signalling pathway. *Nature* 2005;436:792.
38. Xia Z, Dickens M, Raingeaud J, Davis RJ, Greenberg ME. Opposing effects of ERK and JNK-p38 MAP kinases on apoptosis. *Science* 1995;270:1326–31.
39. Wang L, Pan Y, Dai JL. Evidence of MKK4 pro-oncogenic activity in breast and pancreatic tumors. *Oncogene* 2004;23:5978–85.
40. Fu H, Subramanian RR, Masters SC. 14-3-3 Proteins: structure, function, and regulation. *Annu Rev Pharmacol Toxicol* 2000;40:617–47.
41. Hermeking H. The 14-3-3 cancer connection. *Nat Rev Cancer* 2003;3:931–43.
42. van Hemert MJ, Steensma HY, van Heusden GP. 14-3-3 proteins: key regulators of cell division, signalling and apoptosis. *Bioessays* 2001;23:936–46.
43. Iacobuzio-Donahue CA, Ashfaq R, Maitra A, et al. Highly expressed genes in pancreatic ductal adenocarcinomas: a comprehensive characterization and comparison of the transcription profiles obtained from three major technologies. *Cancer Res* 2003;63:8614–22.
44. Guweidhi A, Kleeff J, Giese N, et al. Enhanced expression of 14-3-3 σ in pancreatic cancer and its role in cell cycle regulation and apoptosis. *Carcinogenesis* 2004;25:1575–85.
45. Nakanishi K, Hashizume S, Kato M, Honjoh T, Setoguchi Y, Yasumoto K. Elevated expression levels of the 14-3-3 family of proteins in lung cancer tissues. *Hum Antibodies* 1997;8:189–94.
46. Villaret DB, Wang T, Dillon D, et al. Identification of genes overexpressed in head and neck squamous cell carcinoma using a combination of complementary DNA subtraction and microarray analysis. *Laryngoscope* 2000;110:374–81.
47. Ferguson AT, Evron E, Umbricht CB, et al. High frequency of hypermethylation at the 14-3-3 σ locus leads to gene silencing in breast cancer. *Proc Natl Acad Sci U S A* 2000;97:6049–54.
48. Cheng L, Pan CX, Zhang JT, et al. Loss of 14-3-3 σ in prostate cancer and its precursors. *Clin Cancer Res* 2004;10:3064–8.
49. Iwata N, Yamamoto H, Sasaki S, et al. Frequent hypermethylation of CpG islands and loss of expression of the 14-3-3 σ gene in human hepatocellular carcinoma. *Oncogene* 2000;19:5298–302.
50. Gasco M, Bell AK, Heath V, et al. Epigenetic inactivation of 14-3-3 σ in oral carcinoma: association with p16(INK4a) silencing and human papillomavirus negativity. *Cancer Res* 2002;62:2072–6.
51. Gasco M, Sullivan A, Repellin C, et al. Coincident inactivation of 14-3-3 σ and p16INK4a is an early event in vulval squamous neoplasia. *Oncogene* 2002;21:1876–81.
52. Mirza ZK, Das KK, Slate J, et al. Gastric intestinal metaplasia as detected by a monoclonal antibody is highly associated with gastric adenocarcinoma. *Gut* 2003;52:807–12.
53. Grotzinger C, Kneifel J, Patschan D, et al. LI-cadherin: a marker of gastric metaplasia and neoplasia. *Gut* 2001;49:73–81.
54. Olliver JR, Wild CP, Sahay P, Dexter S, Hardie LJ. Chromoendoscopy with methylene blue and associated DNA damage in Barrett's oesophagus. *Lancet* 2003;362:373–4.